

MAY 27 1987

Mr. John R. Twiss, Jr.  
Executive Director  
Marine Mammal Commission  
1625 Eye Street, N.W.  
Washington, D.C. 20006

Dear John,

Enclosed for your comment is a request submitted by Sea World, Inc. (P2P) to modify Permit No. 504 to take a replacement false killer whale (Pseudorca crassidens).

If you have any questions regarding this modification request, please contact Wanda Cain (202/673-5348).

Sincerely,

/s/ W. L. Cain

R. B. Brumsted  
Chief  
Permit Division

Enclosure

cc: F/PR, F/PR1  
F/MPR1:UBDOZIER:673-5348:ubd:5/18/87(Disk#1(ubd) mmcr)  
FINAL:by:5/19/87:CORRECTION:sp:05/27/87

FILE COPY

CODE	SURNAME	DATE	CODE	SURNAME	DATE
F/My	<i>[Signature]</i>	5/20/87			
F/PR1	<i>[Signature]</i>	21 May			

NOAA FORM 61-2



## Sea World Enterprises, Inc.

1720 SOUTH SHORES ROAD, SAN DIEGO, CA 92109-9980

LANNY H. CORNELL, D.V.M.  
Senior Vice President  
Zoological Director  
(619) 226-3829

May 7, 1987

Robert Brumsted  
National Marine Fisheries Service  
U. S. Department of Commerce  
Washington, D.C. 20235

Dear Mr. Brumsted:

On March 9th of this year, under the terms and conditions of Permit No. 504, Sea World imported six Pacific black whales (Pseudorca crassidens). As you know, the selection of marine animals from the wild is not always an exact science. Occasionally an animal is acquired and, while it appears to be in good health, can be fraught with internal disease and/or parasites which lead to its death.

Such was the case with one of the black whales. A female, 329 cm long, died in transit to San Diego aboard a charter 707 jet freighter. The animal showed no warning signs prior to death. Necropsy showed severe parasitism and pulmonary edema, which was the likely result of the parasite load and compromised the lungs and liver.

The other five whales, although having their share of parasites as well, are progressing nicely at our San Diego park.

This letter is to request we be allowed to replace this single animal which died. As you know, this is an infrequent request from Sea World, and we would appreciate your approval. Copies of the necropsy report and laboratory results are enclosed.

Sincerely,

Lanny H. Cornell, D.V.M.

LHC/ldf

A Harcourt Brace Jovanovich Company 

Sea World is an Accredited Institution of the American Association of Zoological Parks and Aquariums.





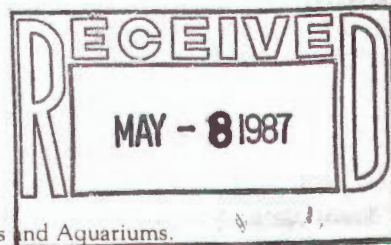

SEA WORLD, SAN DIEGO

NECROPSY REPORT

GENUS/SPECIES: Psuedorca crassidens

I.D. NO. SWC-Pc-8731

DATE/TIME OF DEATH: 4-12-87/1900

PATH. NO. SW 87087

DATE/TIME OF NECROPSY: 4-13-87/0900

SEX: female

CLINICAL HISTORY PRIOR TO DEATH: Animal died during transport to the United States.

APPEARANCE: The animal is an adult female in good flesh.

WEIGHT: \_\_\_\_\_ LENGTH: 329 cm GIRTH: \_\_\_\_\_

GROSS NECROPSY FINDINGS:

INTEGUMENT: A 3 cm in length abrasion is present on the ventral surface of the left fluke.

MUSCULOSKELETAL: unremarkable

RESPIRATORY: The lungs are inflated and purple-red in coloration. On cut-surface the lungs are rubbery and all airways ooze whitish foam. The tracheal mucosa is congested and the lumen contains some whitish foam.

CARDIOVASCULAR: unremarkable

GROSS FINDINGS (continued):

DIGESTIVE:

LIVER: The liver is normal in size and coloration. On cut surface some blood oozes from vasculature, and numerous threadlike flukes approximately 4 cm in length are present within the bile ducts. Two thin scars, 6 cm in length, are present within the parenchyma.

STOMACH: Considerable kelp is present within the forestomach and glandular stomach. The mucosa is grossly normal, and no parasites are grossly apparent.

PANCREAS: The pancreas is slightly congested, but otherwise unremarkable.

INTESTINE: Several tapeworms are present within the anterior colon. The intestine is otherwise unremarkable.

UROGENITAL: The bladder lumen is slightly congested.

KIDNEY: unremarkable

ENDOCRINE:

ADRENAL: unremarkable

THYROID: unremarkable

REPRODUCTIVE: The ovaries appear bilaterally quiescent. The uterus is unremarkable and the cervix is closed.

LYMPHATICS: The sublumbar lymph nodes are slightly congested.

SPLEEN: unremarkable

NERVOUS SYSTEM: unremarkable

ADDITIONAL COMMENTS:

HISTOPATHOLOGY:

PARASITES: numerous flukes in bile ducts; numerous tapeworms in intestine

CULTURES:

DIAGNOSIS:

PRIMARY: severe acute pulmonary edema  
SECONDARY: parasitism

CURATOR: \_\_\_\_\_

VETERINARIAN: Bur E. J. OVM

TECHNICIAN: \_\_\_\_\_



HISTOPATHOLOGY

Animal I.D. SWC-Pc-8731

Pathology No. SW 87087

Lung: The only change seen in the lung was edema of alveoli and bronchi and to a lesser extent in some interstitial tissue.

Heart: The myocardial fibers are pale. It is difficult to determine if this change is postmortem autolysis or hydrophic degeneration.

Liver: A moderate congestion of the sinusoids and central veins was evident, especially near the main bile duct. The bile duct papillae and adjacent duodenum contain parasites that have some characteristics of trematodes.

Spleen: unremarkable

Lymph nodes: The lymph nodes were moderately edematous.

All other tissues were essentially normal.

DIAGNOSIS: 1. pulmonary edema  
2. parasitism - trematode

Lynn A. Griner, D.V.M.

May 4, 1987